SHANIGARAM VENKATESHWARLU 15/12/2020 17:17:41

69 Years Male SRINIVASA HEART CENTRE,HNK,WGL.

Rate	60
RR	1000
PR	152
QRSD	94
QT	385
QTcB	385
QTcF	385
--AXIS--	
P	49
QRS	-9
T	29

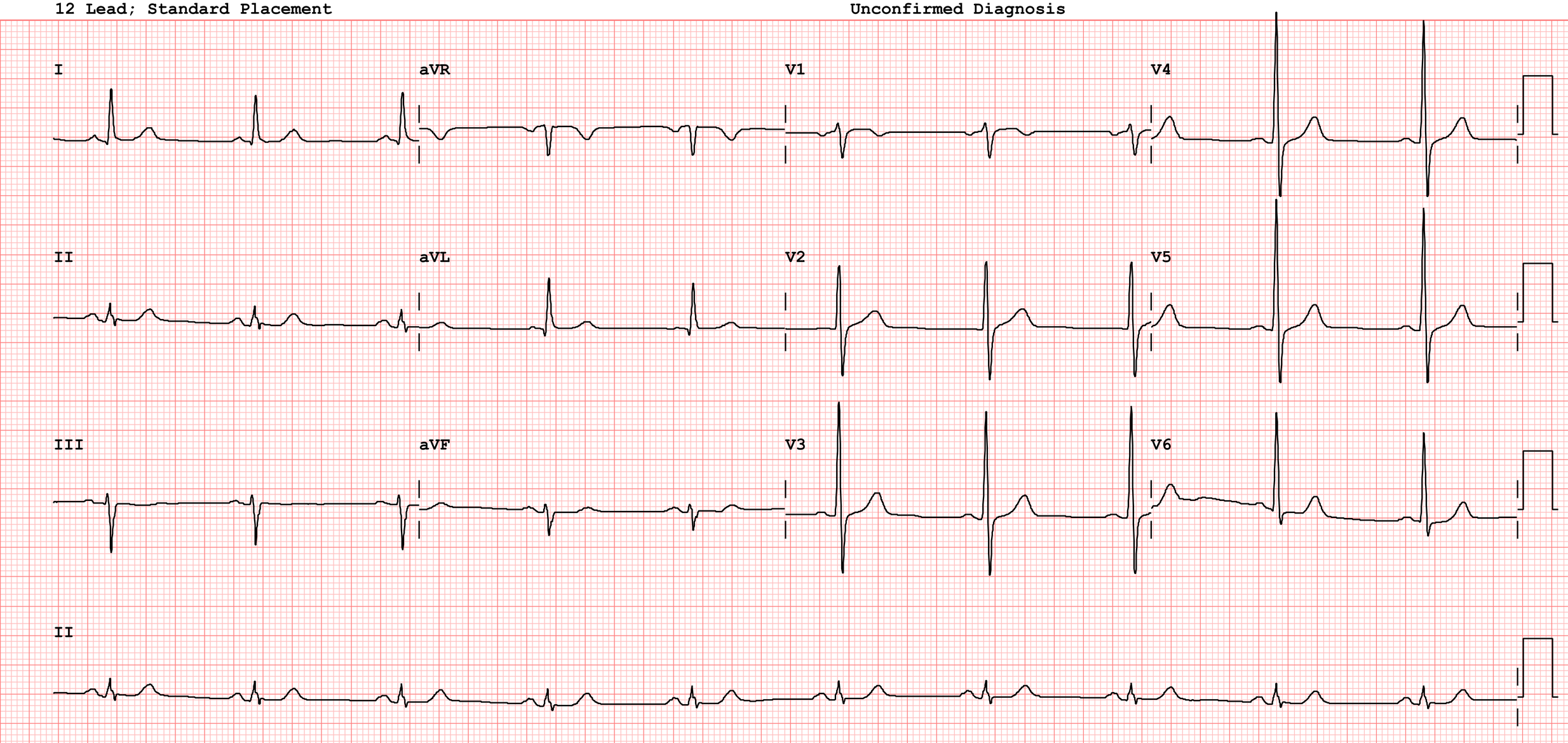
. SINUS RHYTHM.....normal P axis, V-rate 50- 99

. ABNORMAL R-WAVE PROGRESSION, EARLY TRANSITION.....QRS area>0 in V2

- OTHERWISE NORMAL ECG -

12 Lead; Standard Placement

Unconfirmed Diagnosis



Device: Speed: 25 mm/sec Limb: 10 mm/mV Chest: 10.0 mm/mV F 60~ 0.15-150 Hz 100B CL P?